CTA BRAIN

Patient position	Supine, IOML perpendicular to table (have patient tuck chin to chest) see image top left
Contrast	IV = 100 mL contrast
Injection rate	3.5 mL/sec with 7-12 sec delay to scan post contrast
Respiration	Breath hold
Scan parameters	Base of skull to vertex. Use head SFOV
NOTES	SKIP the non-contrast portion IF patient had a non-con head CT WITHIN 6 hours.



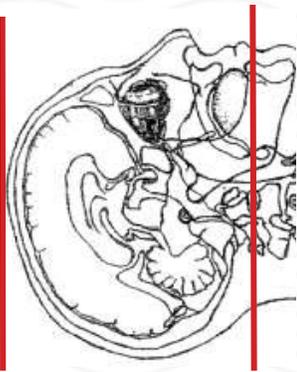

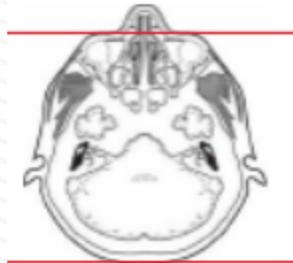

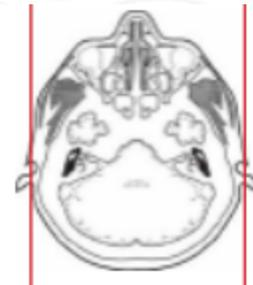

PLANE	ALGORITHM	THICKNESS	DFOV	
Axial	Brain	5.0 mm	approx 220 mm	
Axial	Bone	5.0 mm		
Coronal & Sagittal	Brain	5.0 mm		Reformats
INJECT CONTRAST	7-12 sec delay	BEFORE SCAN	ARTERIAL PHASE	
Axial + C	Brain	1.25 mm		
Coronal & Sagittal + C	Brain	0.75 mm		Reformats
3D MIP POST CONTRAST				

NOTES:

- LMP on pts of child-bearing age
- Shield children when possible
- Follow GFR and metformin protocol for contrast studies

Any deviation from protocol MUST be Radiologist approved. Rad Director will be notified if this occurs without prior approval.