

## **MRI BRAIN - ACUTE STROKE (without contrast)**

Indications	Acute Stroke - symptoms beginning LESS THAN 24 hours prior to the scan.
Localizer	3 plane scout

PLANE	SEQUENCE	FAT SAT	MODE	SLT/SP	FOV	NOTES
Axial	DWI			5 / 1.5	24 cm	
Sagittal	T1			5 / 1.5	24 cm	
Axial	T1			5 / 1.5	24 cm	
Axial	T2			5 / 1.5	24 cm	
Axial	FLAIR			5 / 1.5	24 cm	
Axial	GRE			5 / 1.5	24 cm	perform your scanner equilivant. 3D SWAN preferred; GRE if time constraints / pt motion

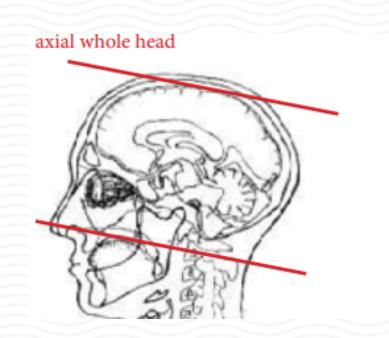

3D TOF slab

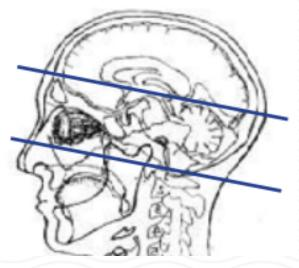

Any deviation from protocol MUST be Radiologist approved. Rad Director will be notified if this occurs without prior approval.