MRI BRAIN (NON-ACUTE STROKE)

Indications				Headache, dementia		
Localizer				3 plane scout		
PLANE	SEQUENCE	FAT SAT	MODE	SLT/SP	FOV	NOTES
Sagittal	T1			5/1.5	24 cm	must cover entire brain
Axial	T1			5/1.5	24 cm	
Axial	T2			5/1.5	24 cm	
Axial	FLAIR	Y		5/1.5	24 cm	
Axial	DWI		ADC MAP	9 5/1.5	24 cm	B0 and B1000 eADC when available
Axial	GRE, SWI			5/1.5	24 cm	Perform your scanner equivilant
Coronal	T2			5 / 1.5	24 cm	must cover entire brain

ADD Sagittal FLAIR for patients with optic neuritis or < 50 y/0 with atypical or unexplained neurologic symptoms



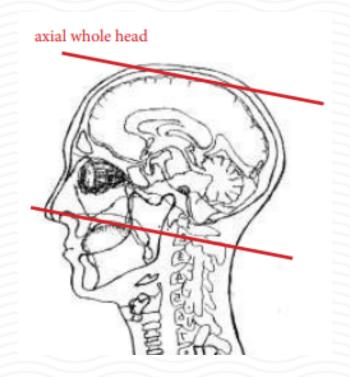

Any deviation from protocol MUST be Radiologist approved. Rad Director will be notified if this occurs without prior approval.