MRI PELVIS BONY WITHOUT CONTRAST

Patient Position	Supine- feet internally rotated and patient made comfortable with sponges. Do not rotate if suspicion of femoral neck / hip fx.
FOV	Fits to patient/ body part
Localizer	3 plane scout localize



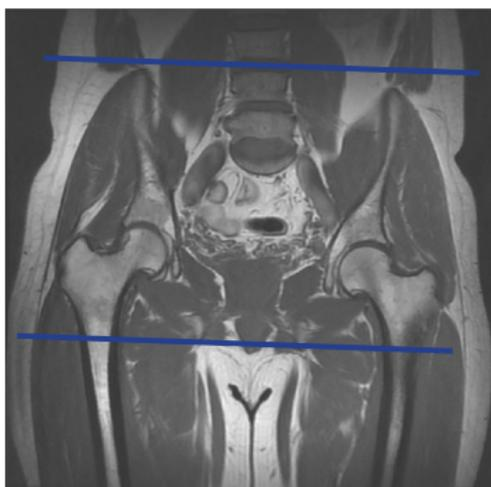

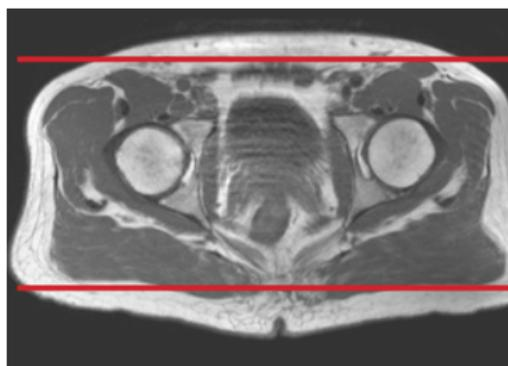

PLANE	SEQUENCE	FAT SAT	MODE	SLT/SP	FOV	NOTES
Coronal	T1				Full FOV	Anterior to ilium to just past sacrum
Coronal	STIR				small FOV	Anterior to ilium to just past sacrum
Axial	T1	N			small FOV	just above iliac crest to level of greater trochanter
Axial	T2	Y			small FOV	just above iliac crest to level of greater trochanter
Sagittal	T2	Y			Full FOV	